

Anatomy of the lactating breast

Glandular and fatty tissue

Cooper's ligaments

Support framework for glandular and fatty tissue

Retromammary fat

Fatty tissue at the back of the breast, at the chest wall

Intraglandular fat

Fatty tissue that is intermingled with the glandular tissue

Subcutaneous fat

Fatty tissue that lies just under the skin

Glandular tissue

Secretory tissue that makes and stores milk



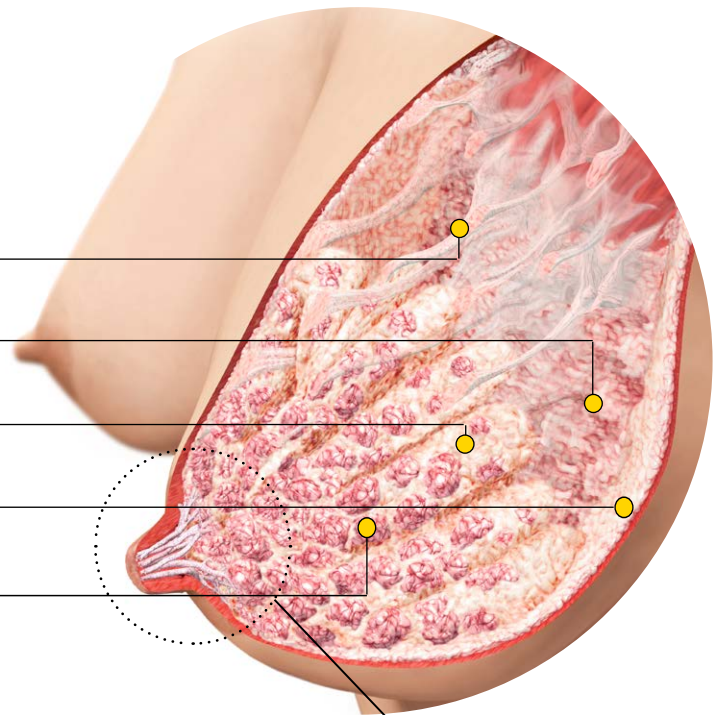

Complex ductal network

Secondary milk ducts

The branching ducts throughout the breast that transport milk from the glandular tissue to the main milk ducts

Main milk ducts

The larger ducts (numbering between 4 – 18) that lead into the nipple – the conventionally described lactiferous sinuses do not exist



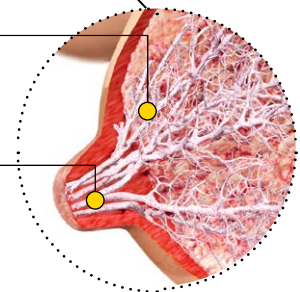

Relevance to practice

| Less than 4% of milk can be stored in the ducts, making milk ejections essential for removing milk. Since stress can inhibit milk ejection, being comfortable and relaxed helps milk flow.

| 65% of the glandular tissue lies within a 30 mm radius of the nipple base and the ducts reside close to the skin surface. Pressure on the ducts and tissue in this area can restrict milk flow.

| The ratio of glandular tissue to intraglandular fat varies greatly between women. It is the amount of glandular tissue, not breast size, that determines the ability to make milk.